Les canaux tendino-musculaires

DOCUMENT PEDAGOGIQUE

Ecole de la grue blanche

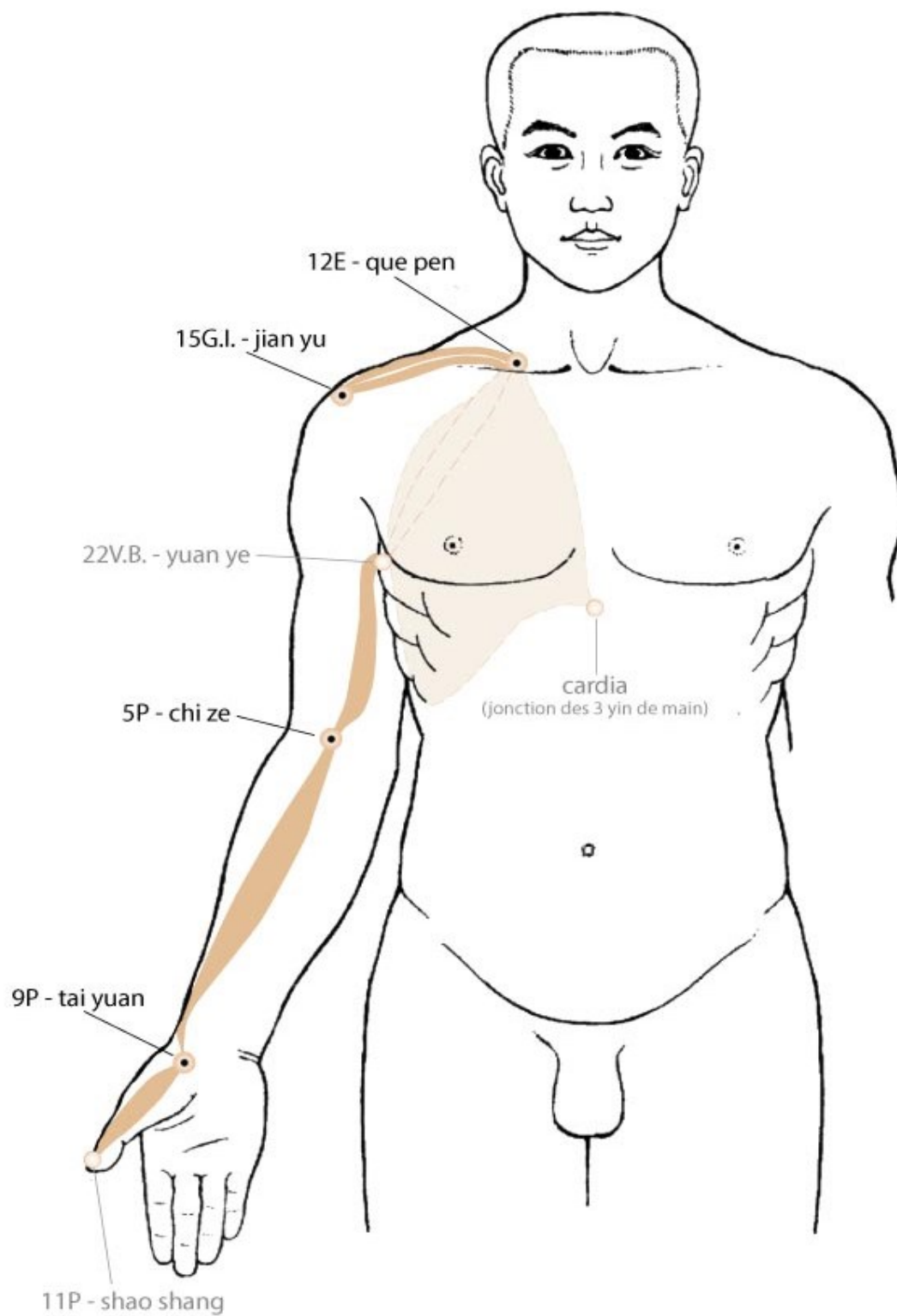

POUMONS



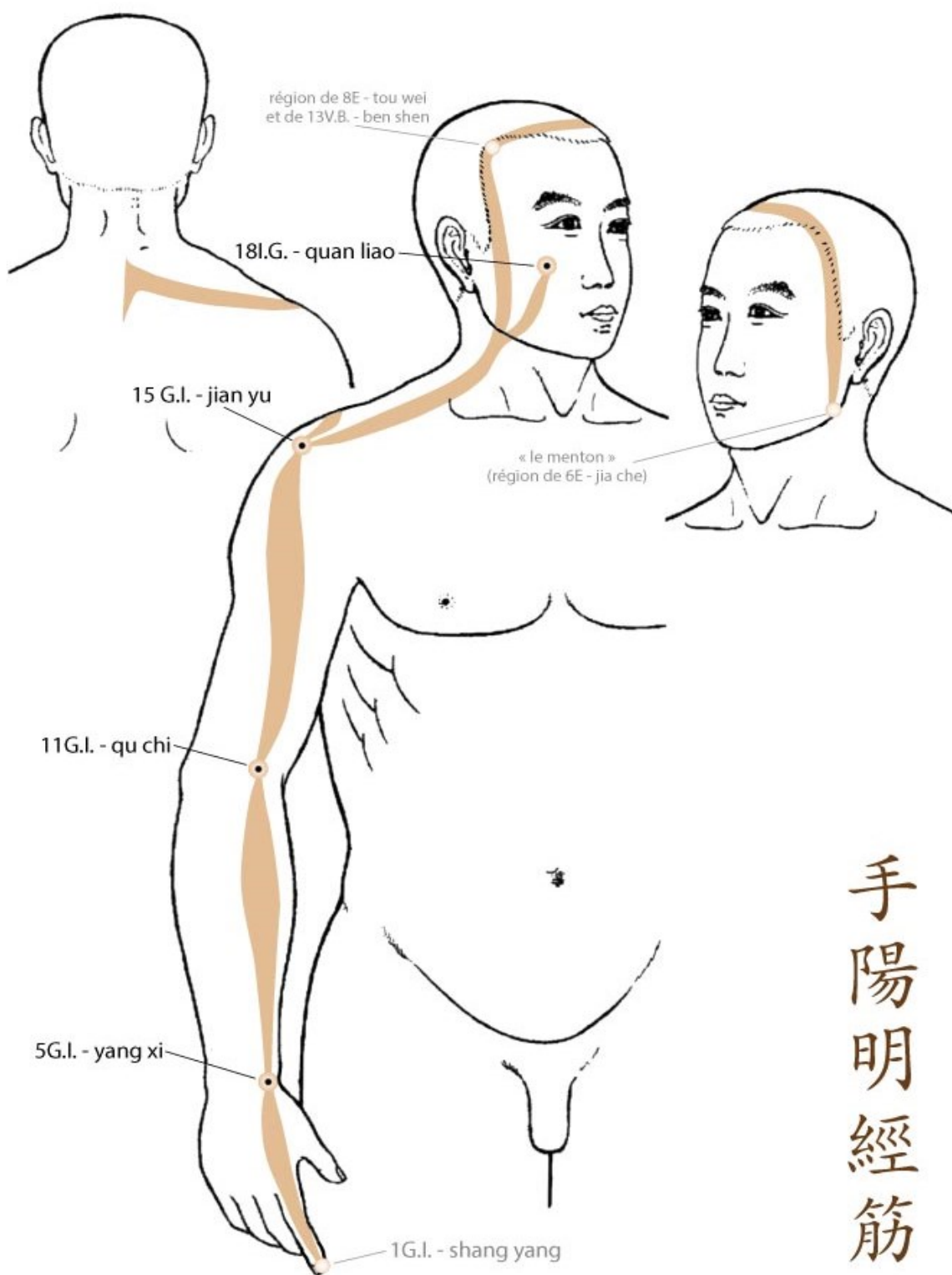

手陽明經筋

GROS INTESTIN



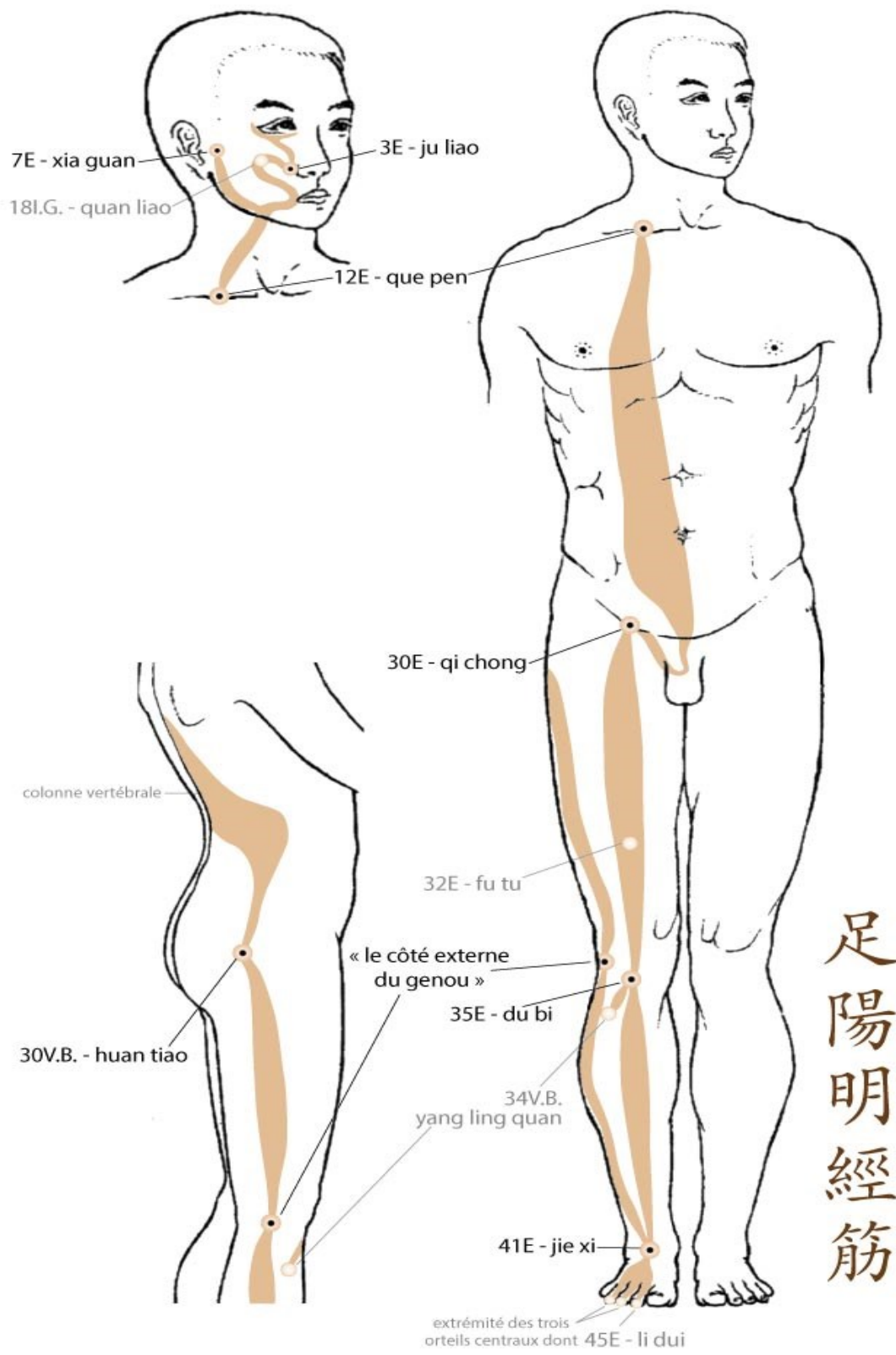

足陽明經筋

ESTOMAC



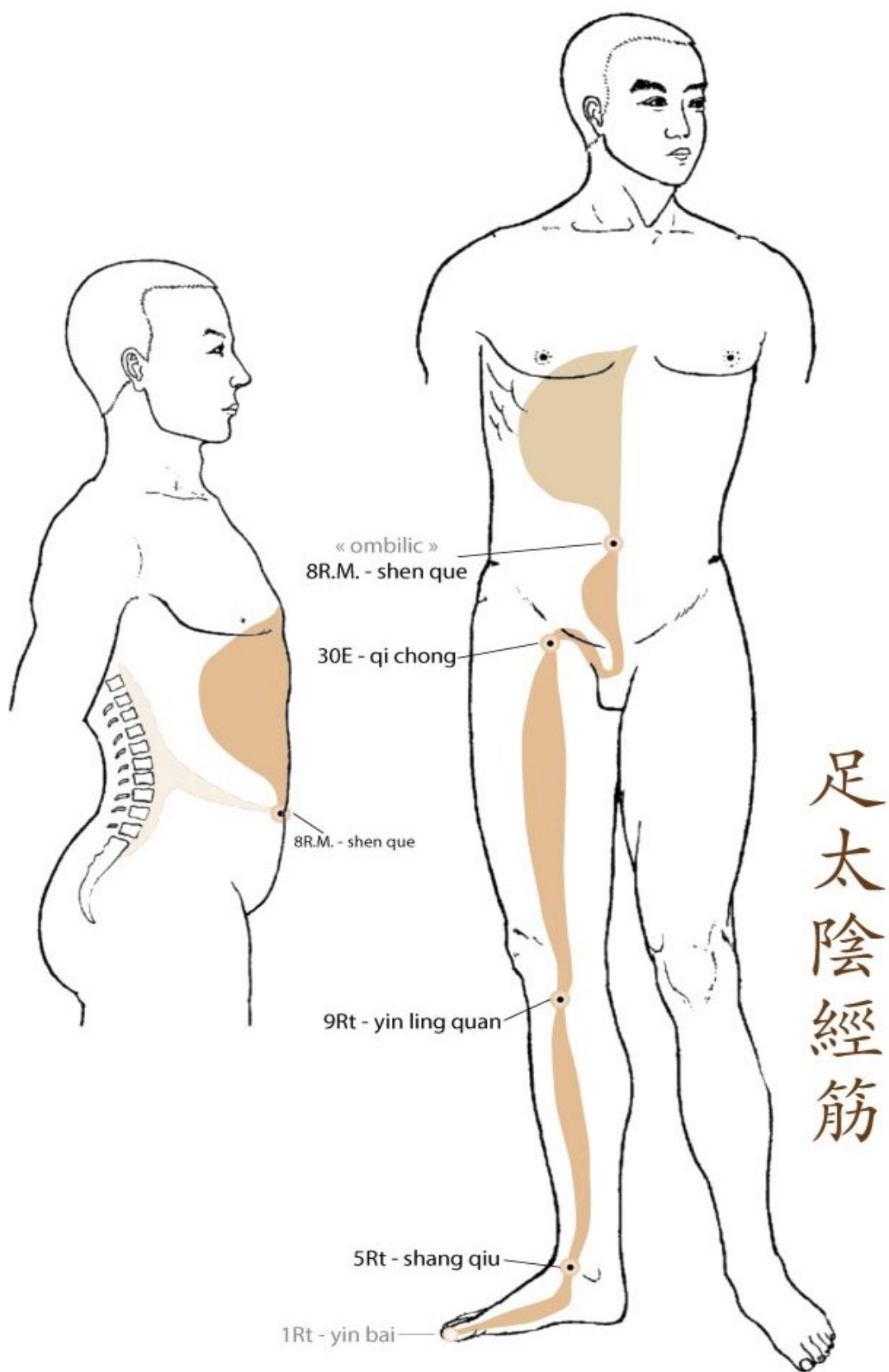

足太陰經筋

RATE

手少陰經筋

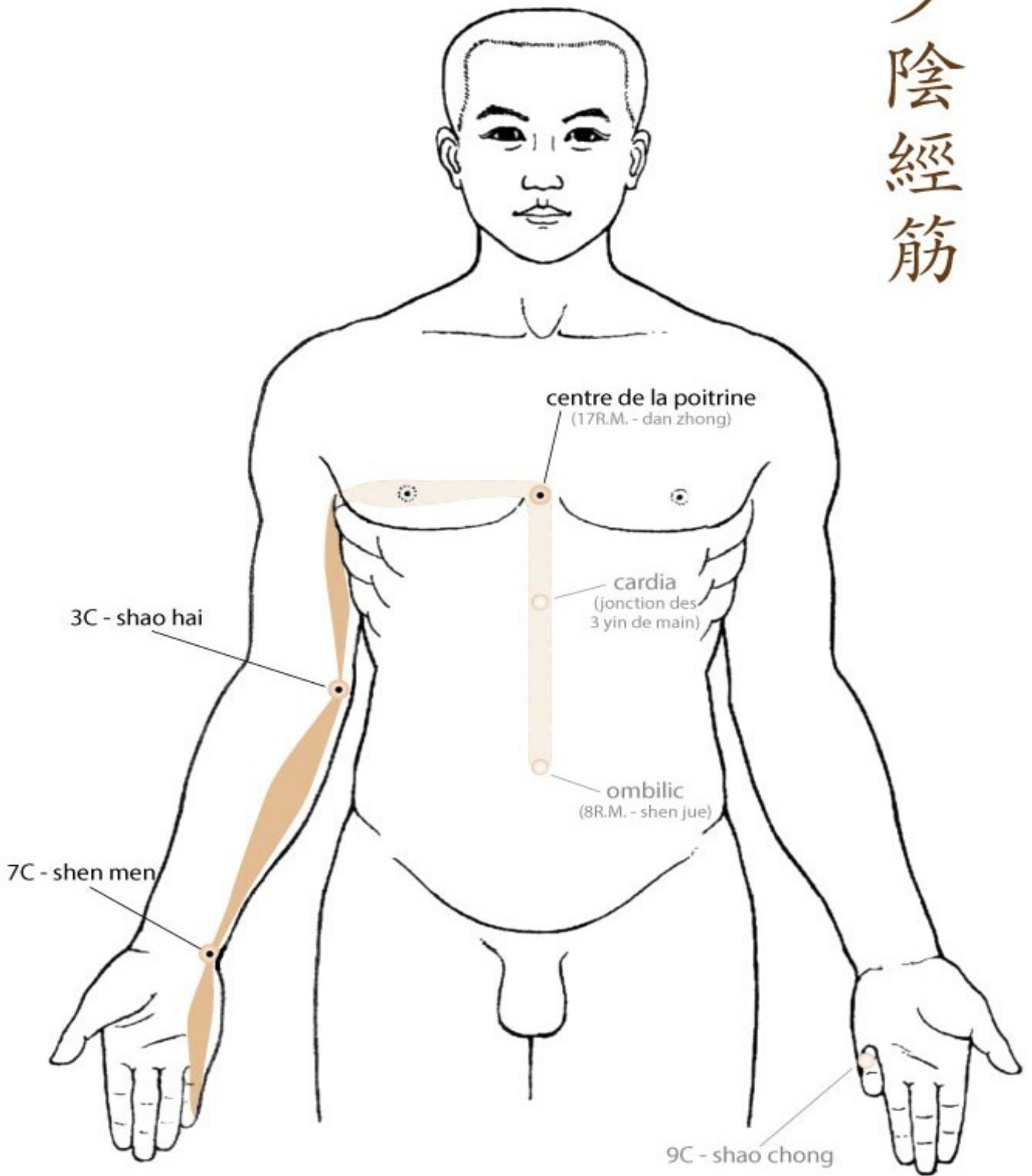

COEUR



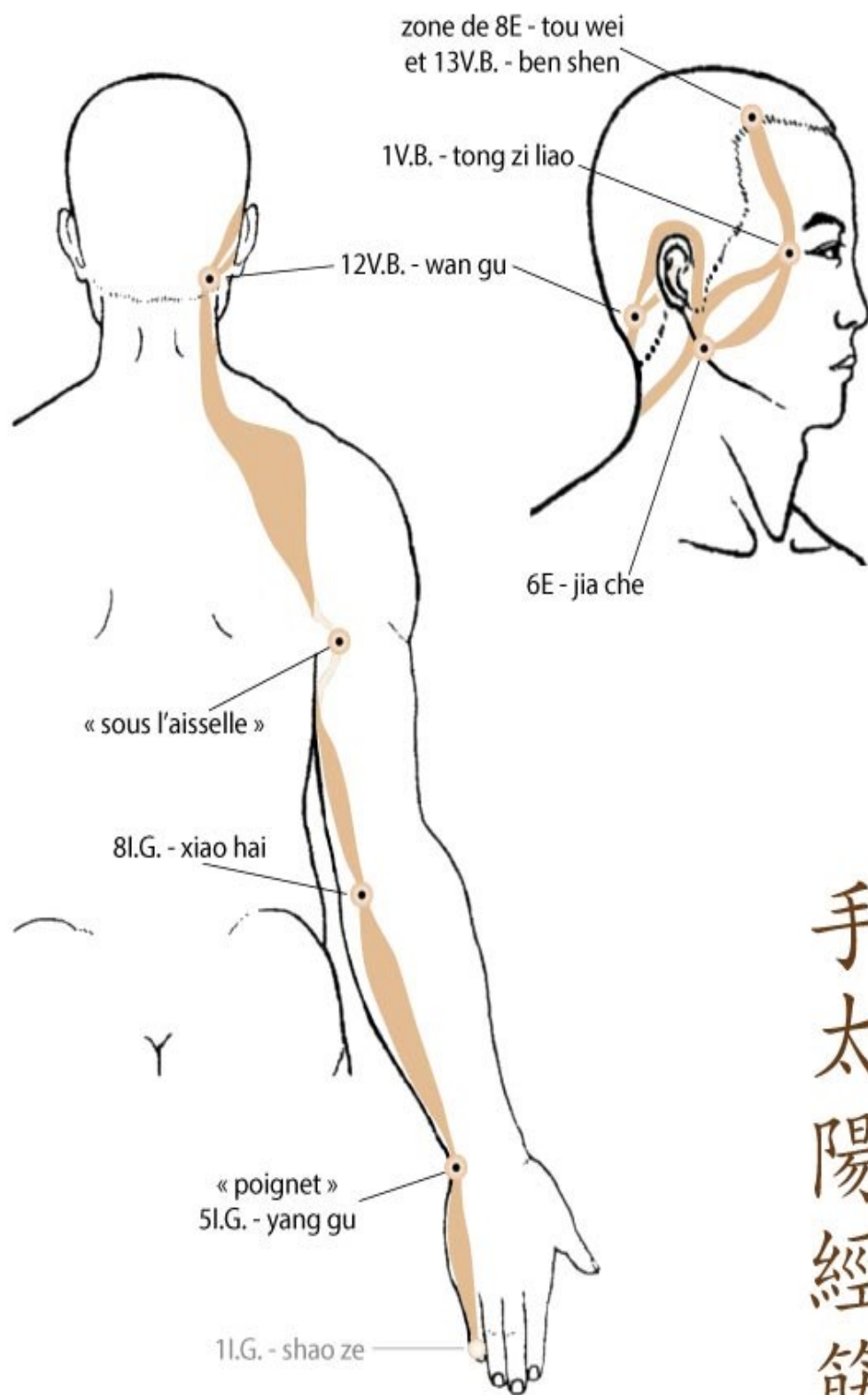

手太陽經筋

INTESTIN GRÊLE



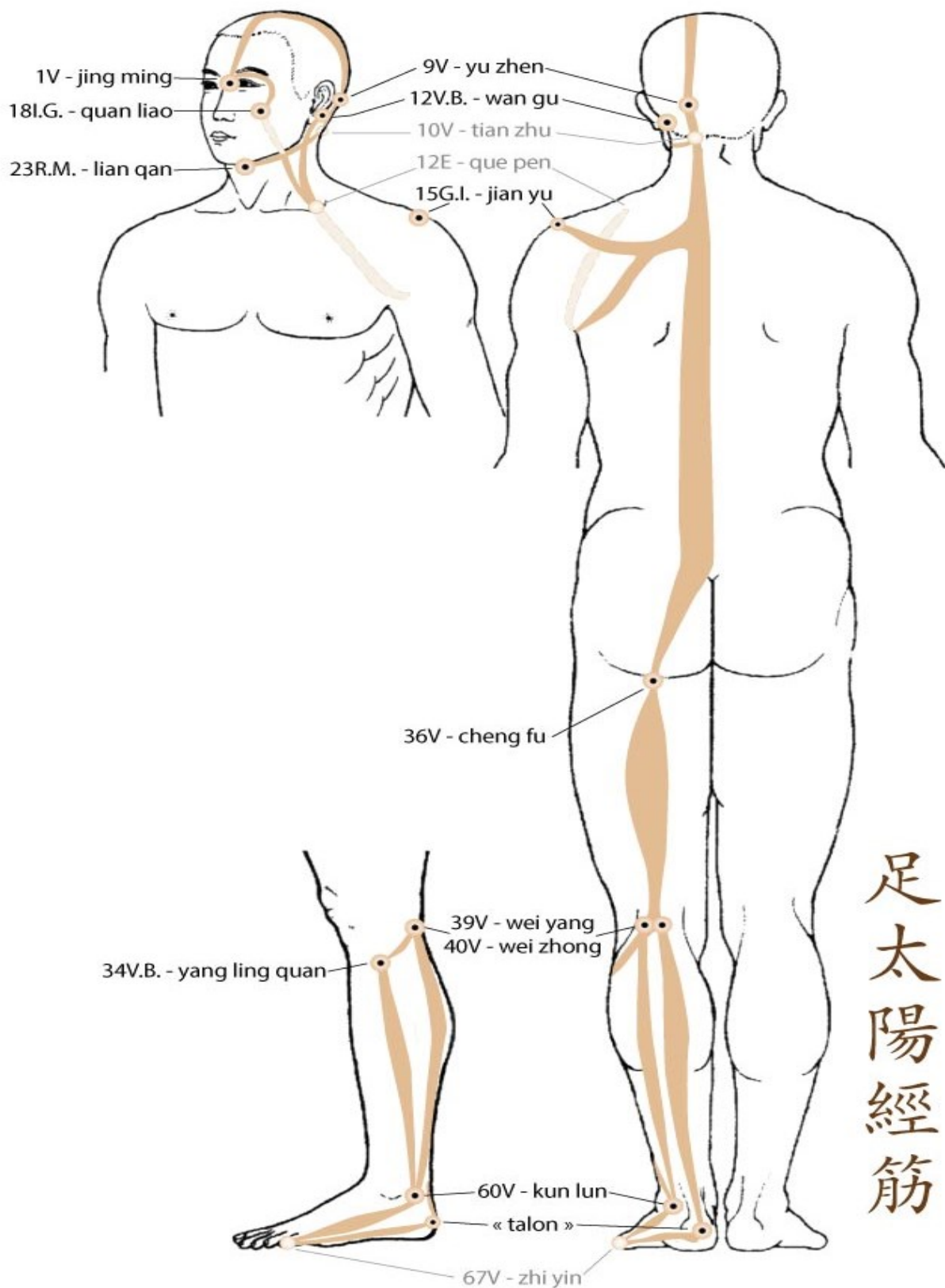

足太陽經筋

VESSIE

足少陰經筋

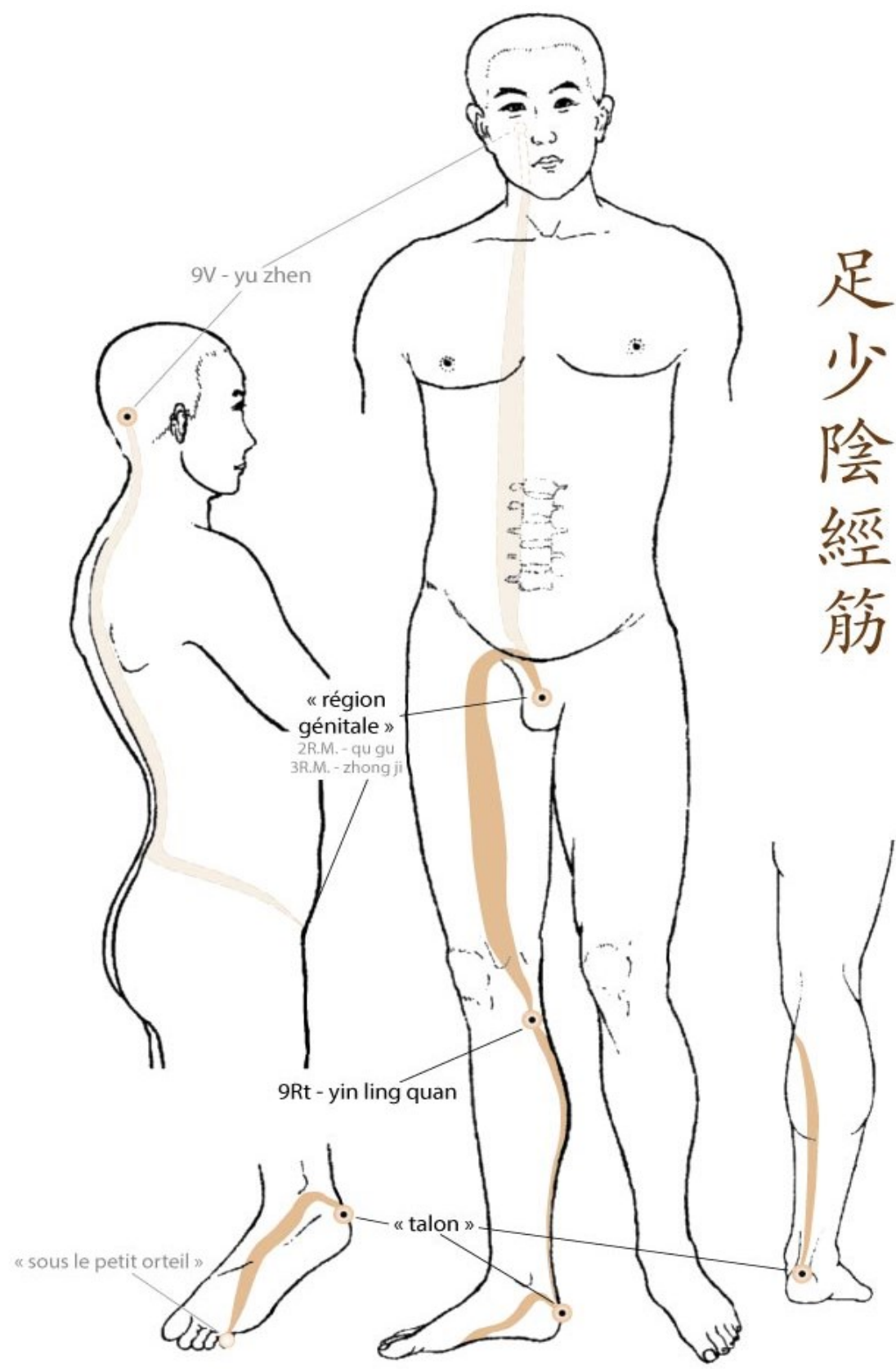

REINS

手心主經筋

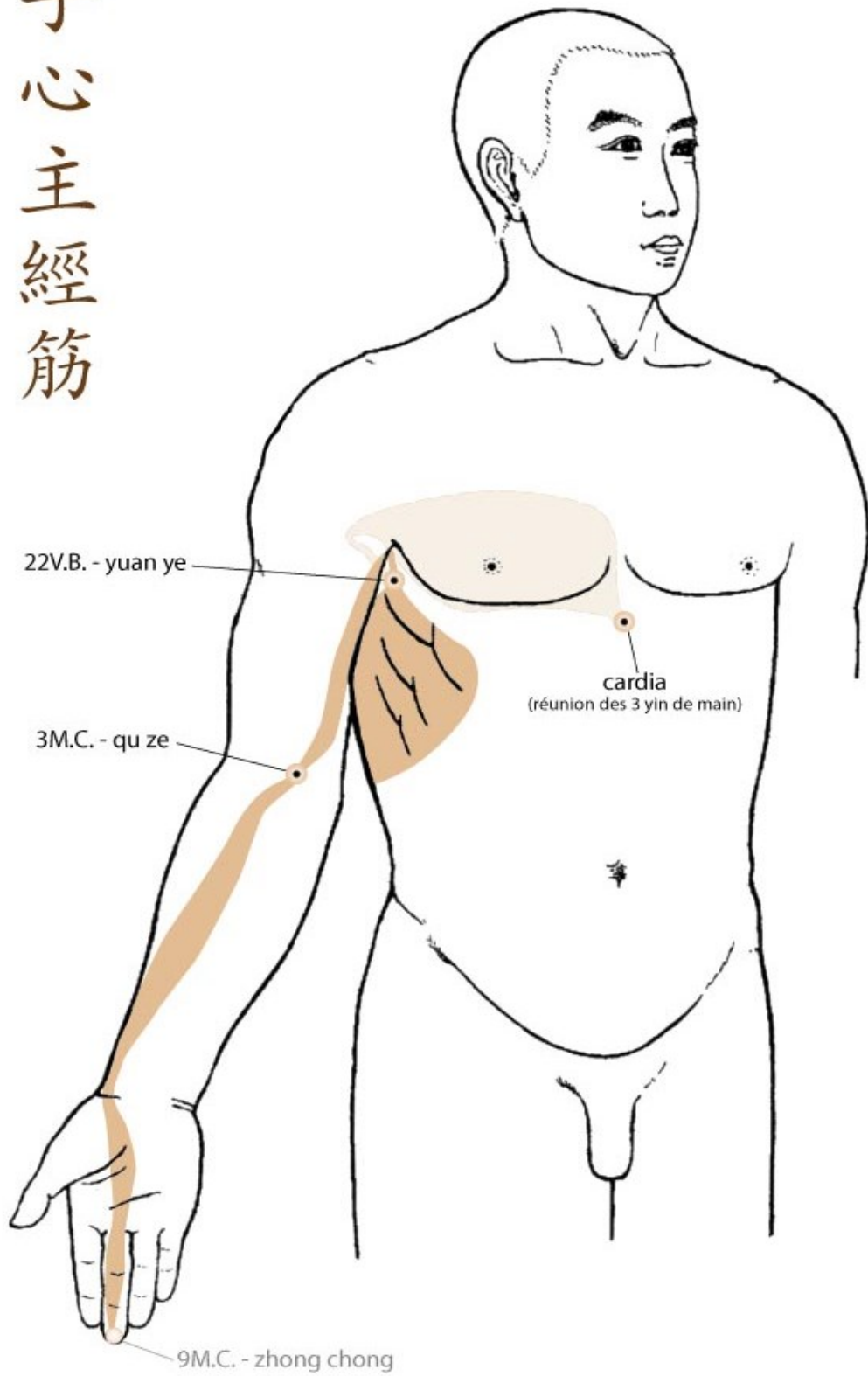

ENVELOPPE DU CŒUR

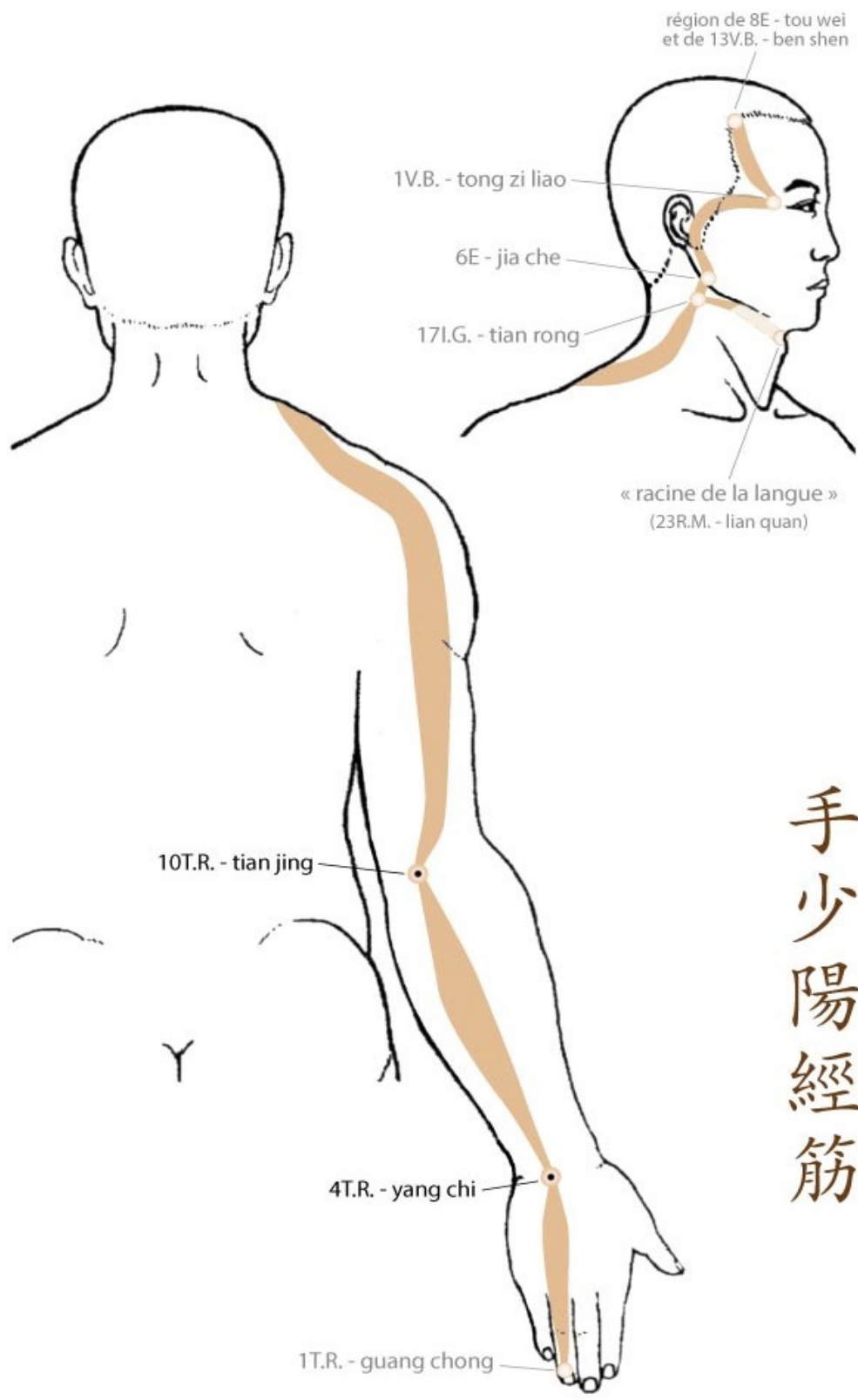

手少陽經筋

TRIPLE RÉCHAUFFEUR



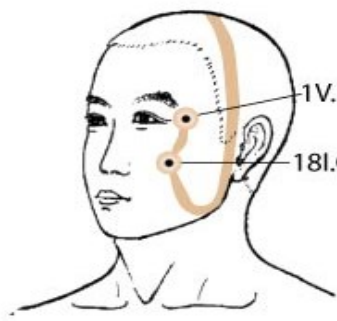

1V.B. - tong zi liao
18I.G. - quan liao



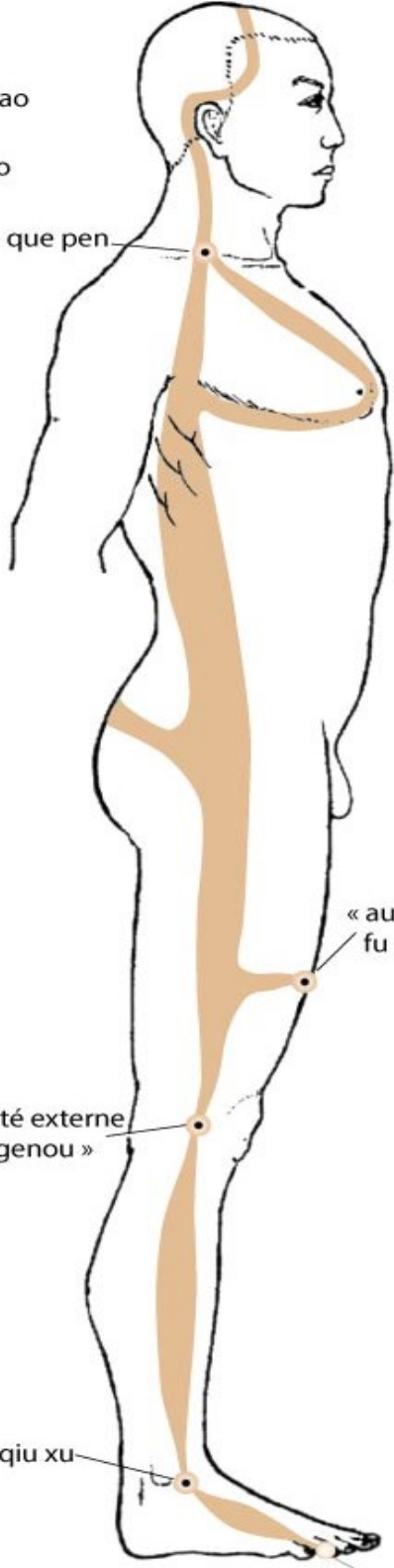

12E - que pen

« au dessus de fu tu - 32E »

« le côté externe du genou »

40V.B. - qiu xu

44V.B. - zu qiao yin

足少陽經筋



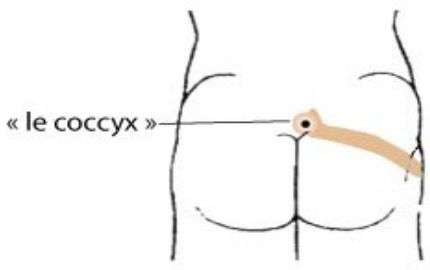

« le coccyx »

VÉSICULE BILIAIRE

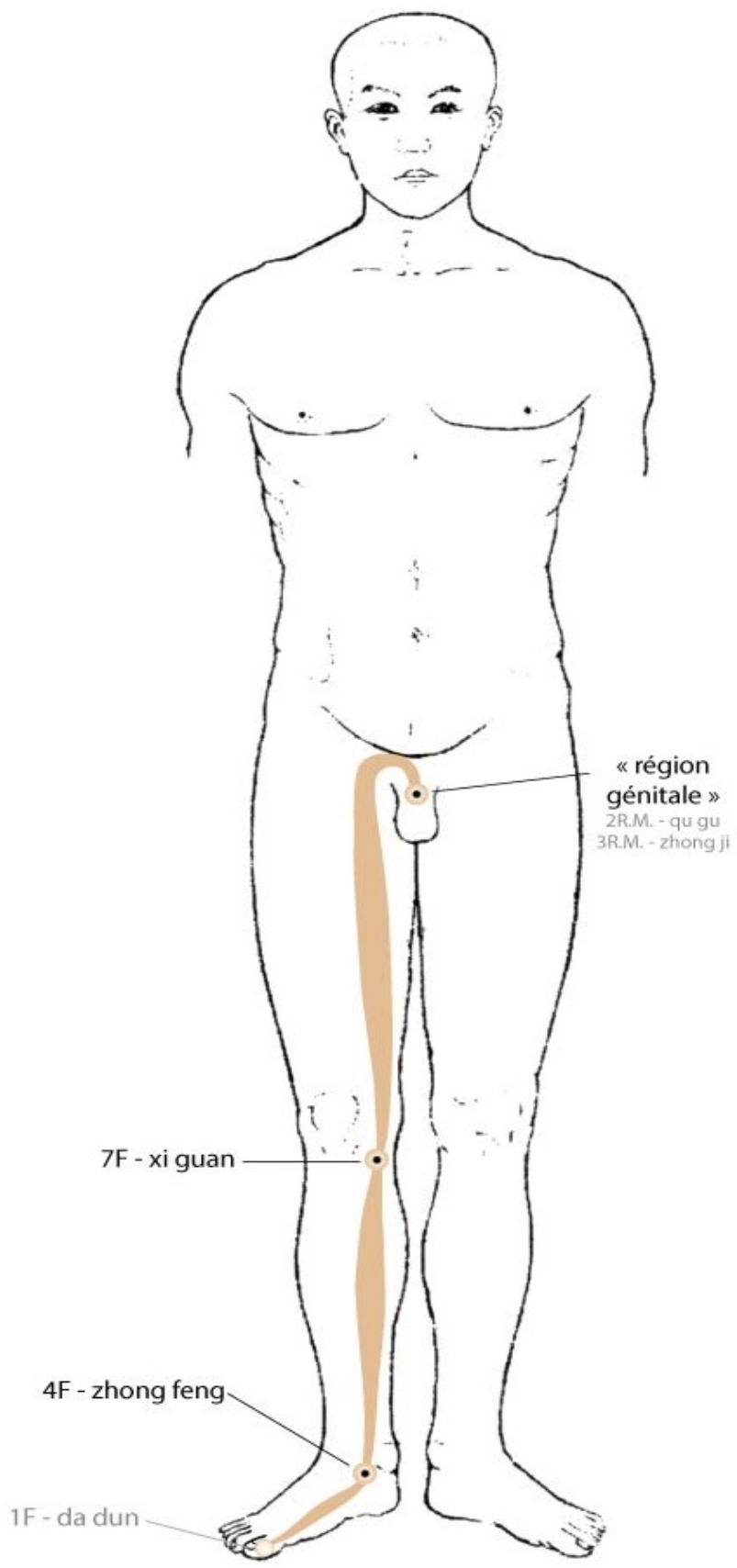

足厥陰經筋

FOIE



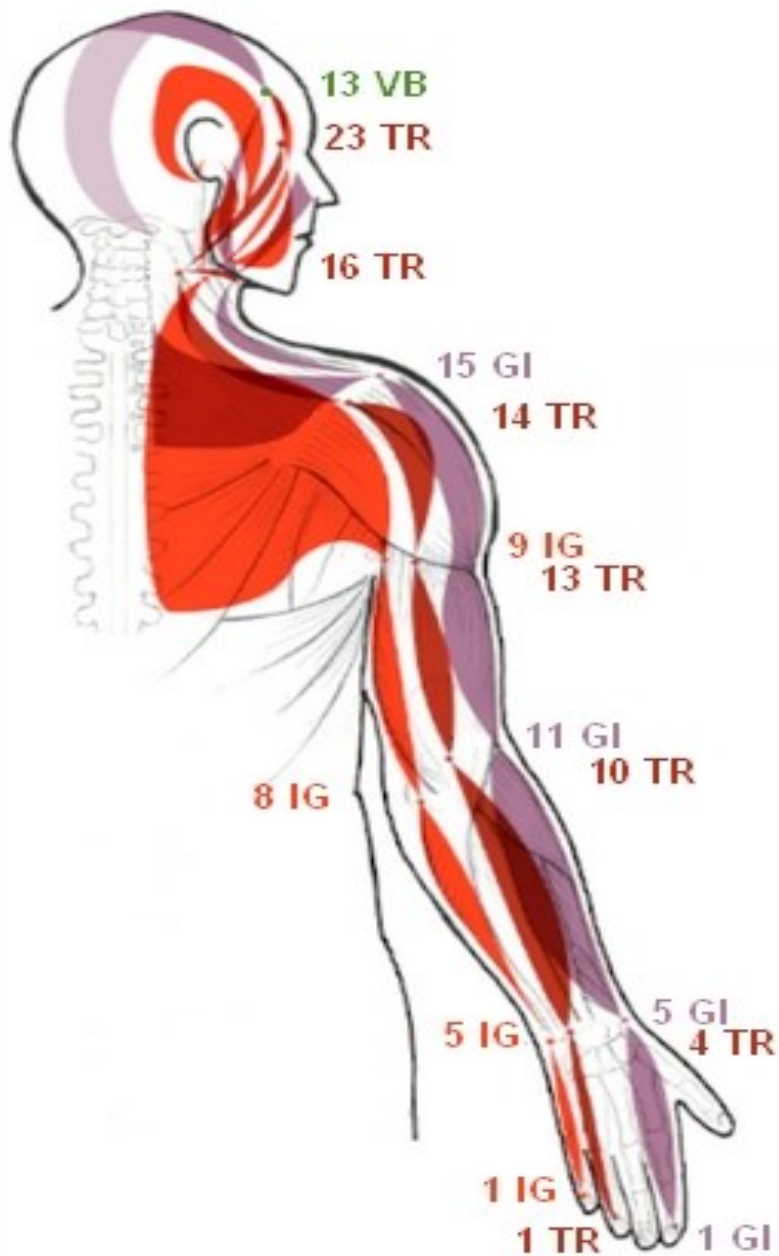

- intestin grêle
- triple réchauffeur
- gros intestin





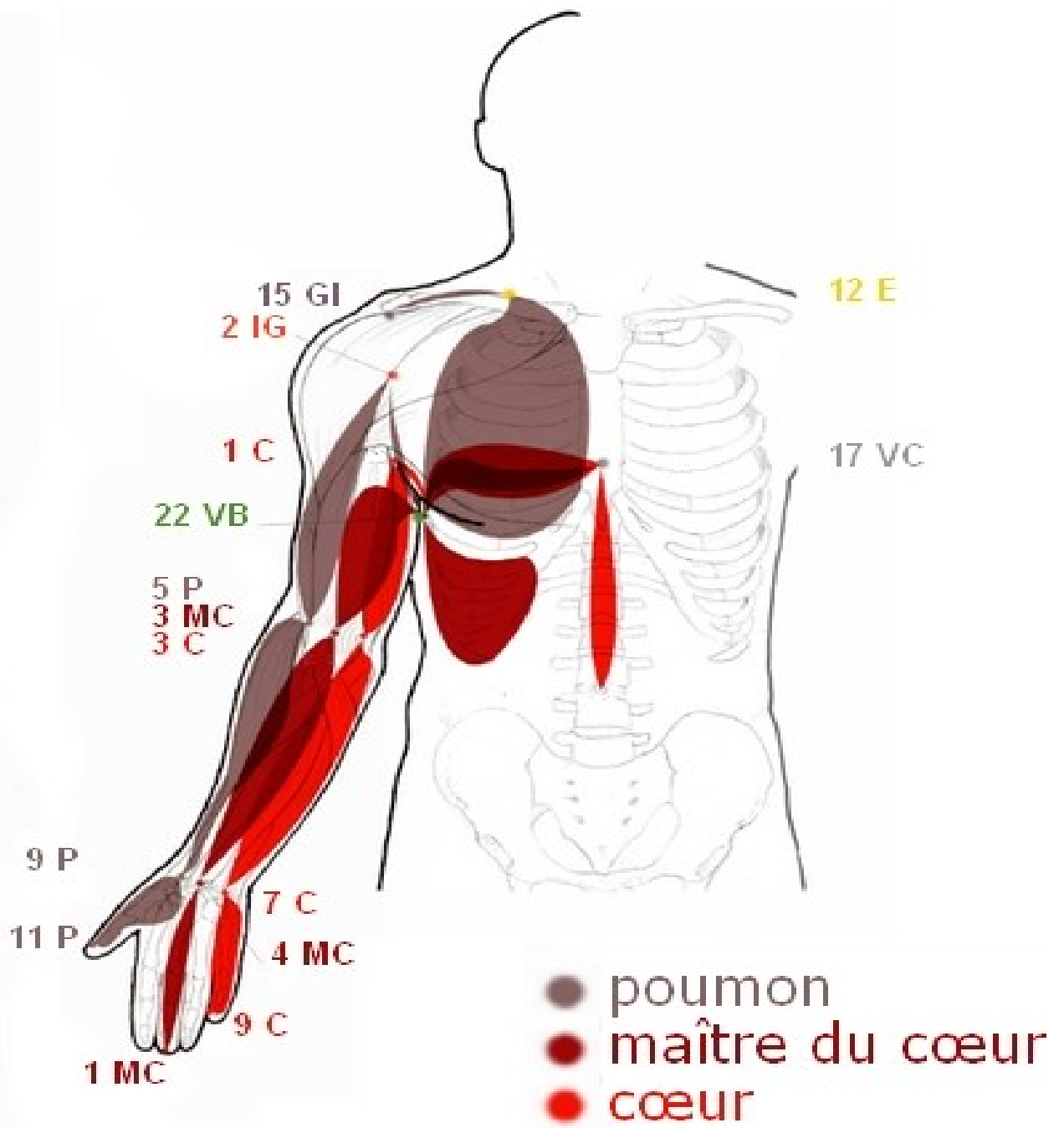

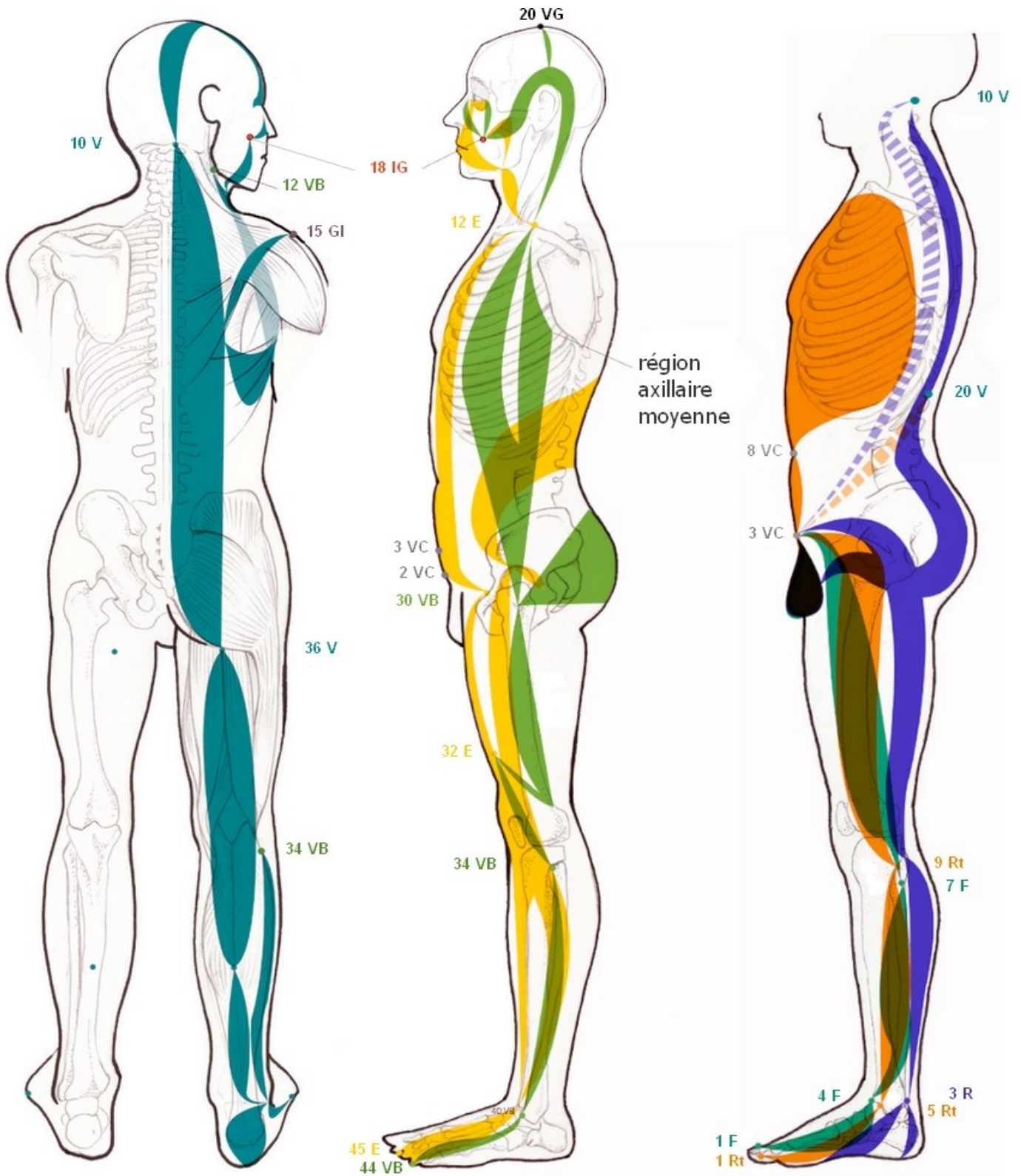

● vessie

● vésicule biliaire

● rein

● estomac

● foie

● rate